

1/2

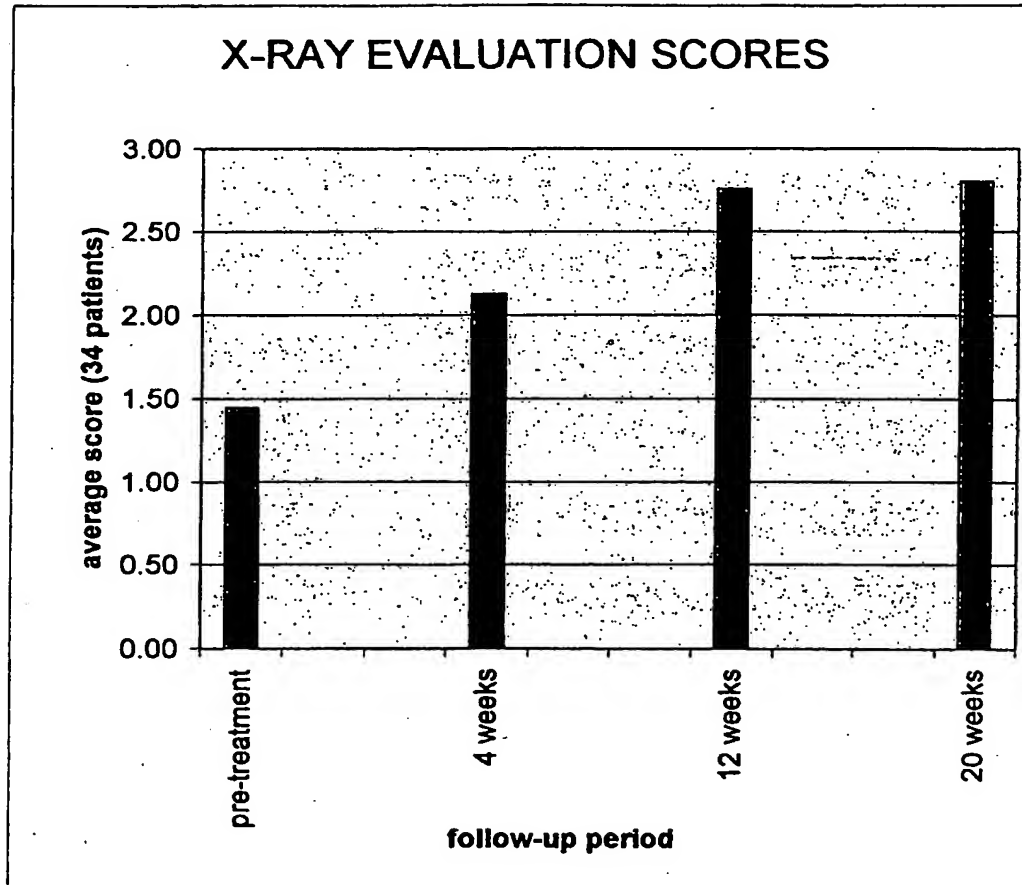

FIG. 1

BEST AVAILABLE COPY

2/2

FIGURE 2. Non-union in a patient after attempts to treat defect conventionally had failed.



FIGURE 3. Same patient treated with the composite hBMP material and internal nail. Complete healing and visible new bone evidenced at 16 weeks post operatively.

BEST AVAILABLE COPY